Practice brain and eye structure identification

VCC Biology 1120

Instructor: Maria Morlin

External Anatomy

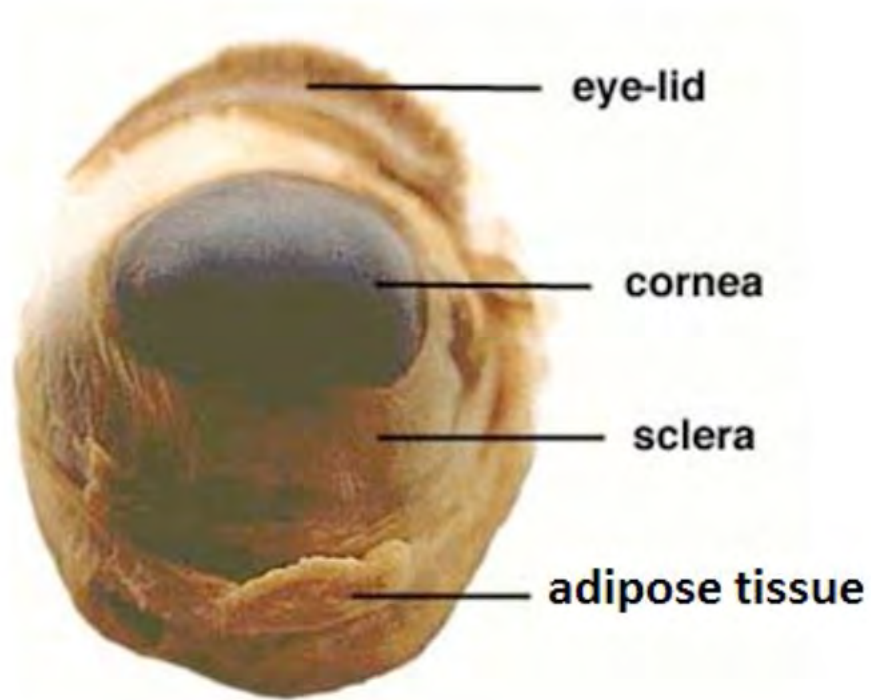

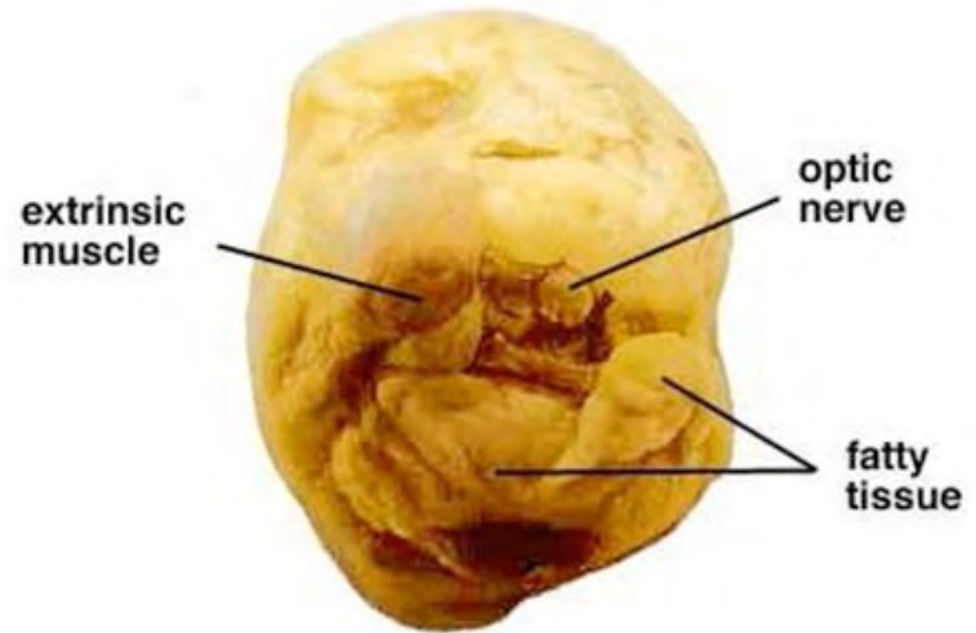

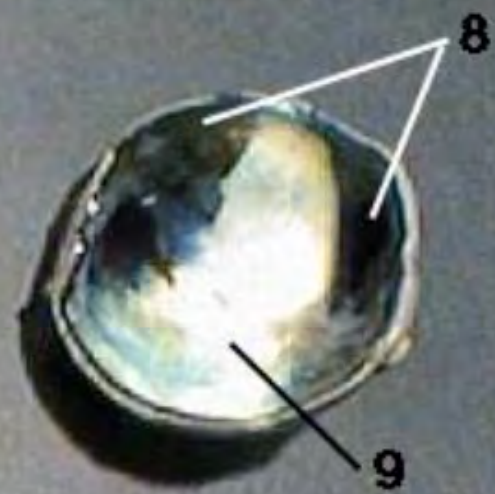

- | | | | |
|----|-------------|-----|-----------------|
| 1. | Cornea | 7. | Ciliary Body |
| 2. | Sclera | 8. | Choroid |
| 3. | Optic Nerve | 9. | Tapetum Lucidum |
| 4. | Iris | 10. | Retina |
| 5. | Pupil | 11. | Lens |
| 6. | Ora Serrata | 12. | Vitreous Humor |



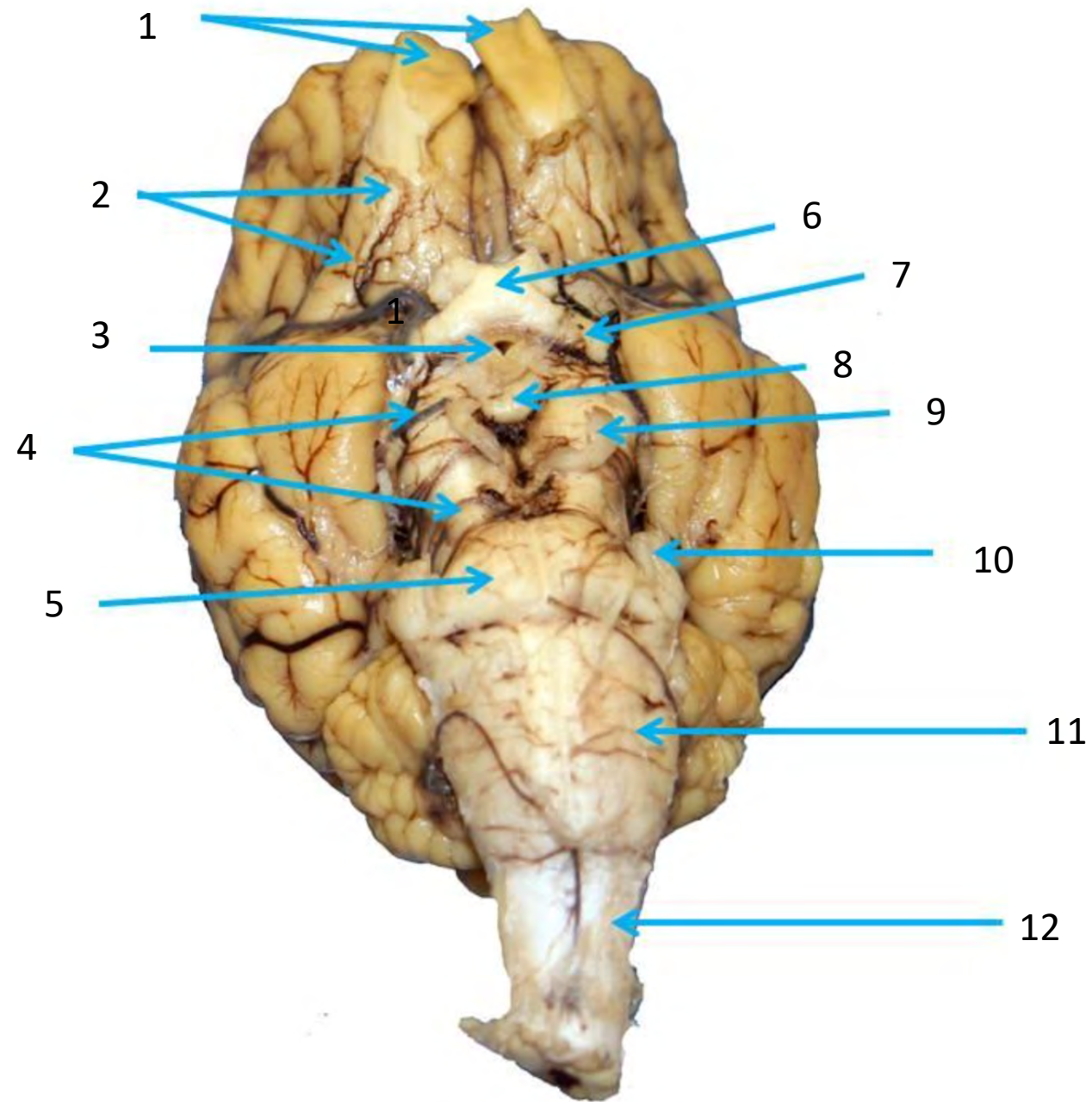

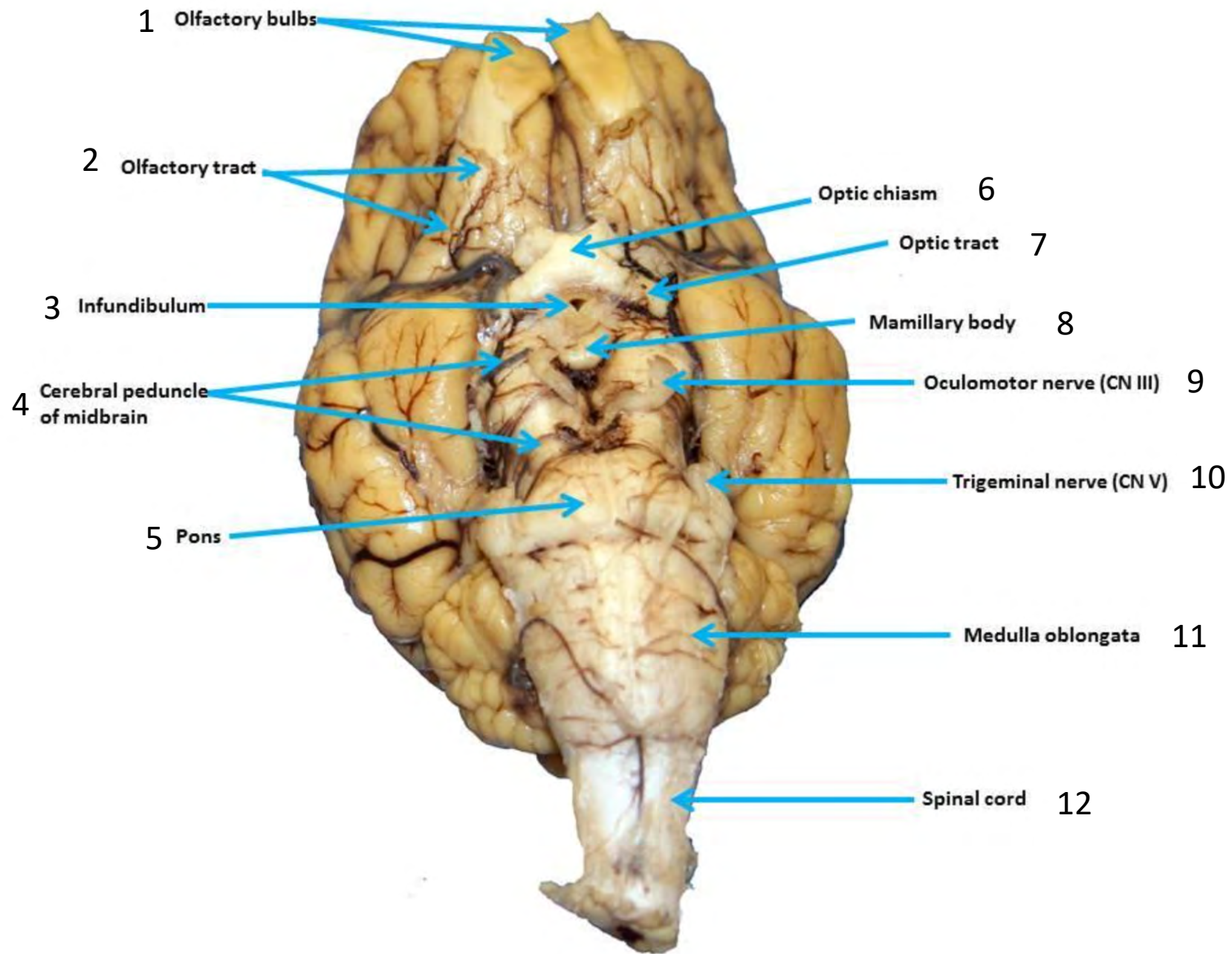

Next

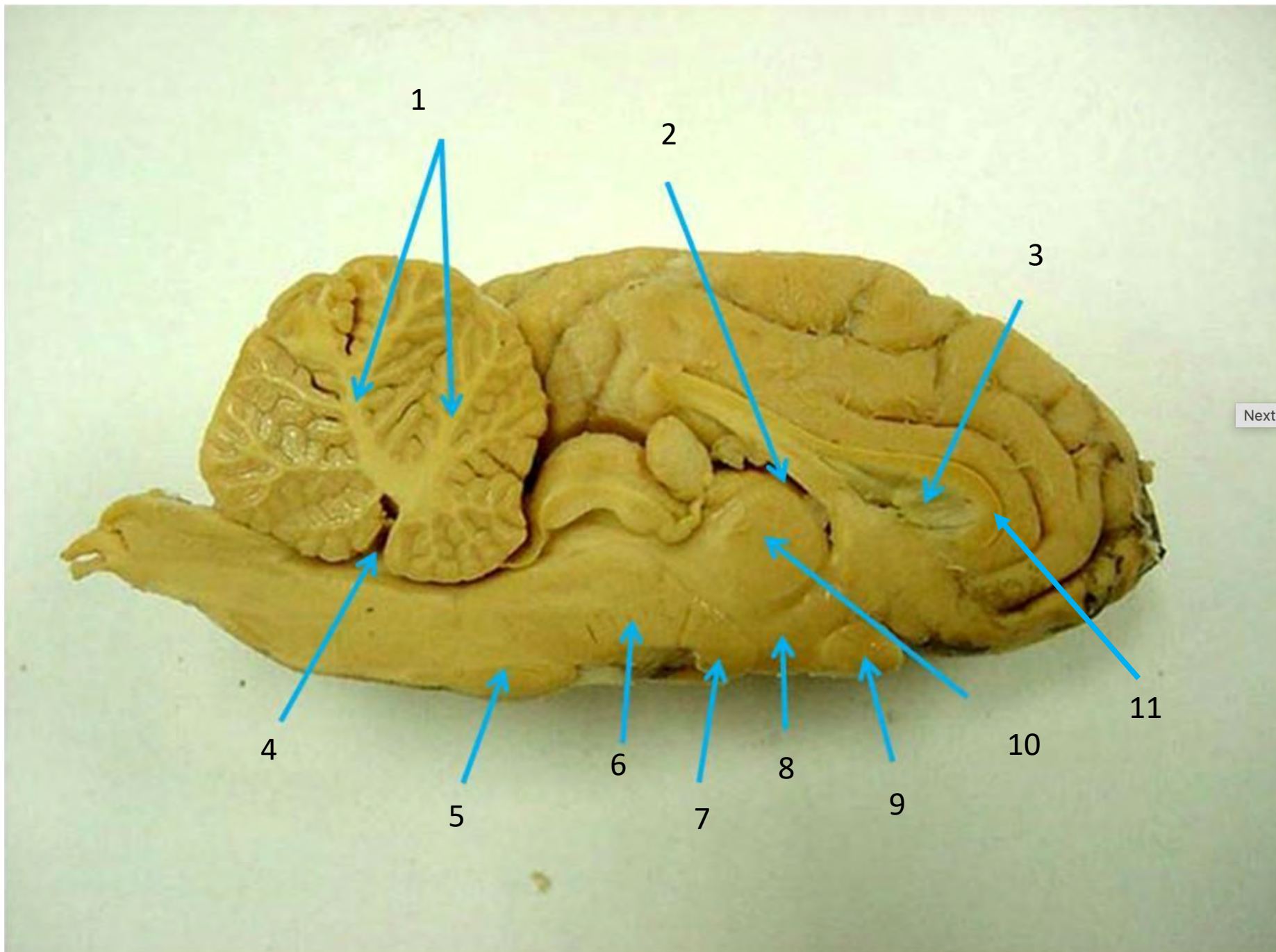

Next



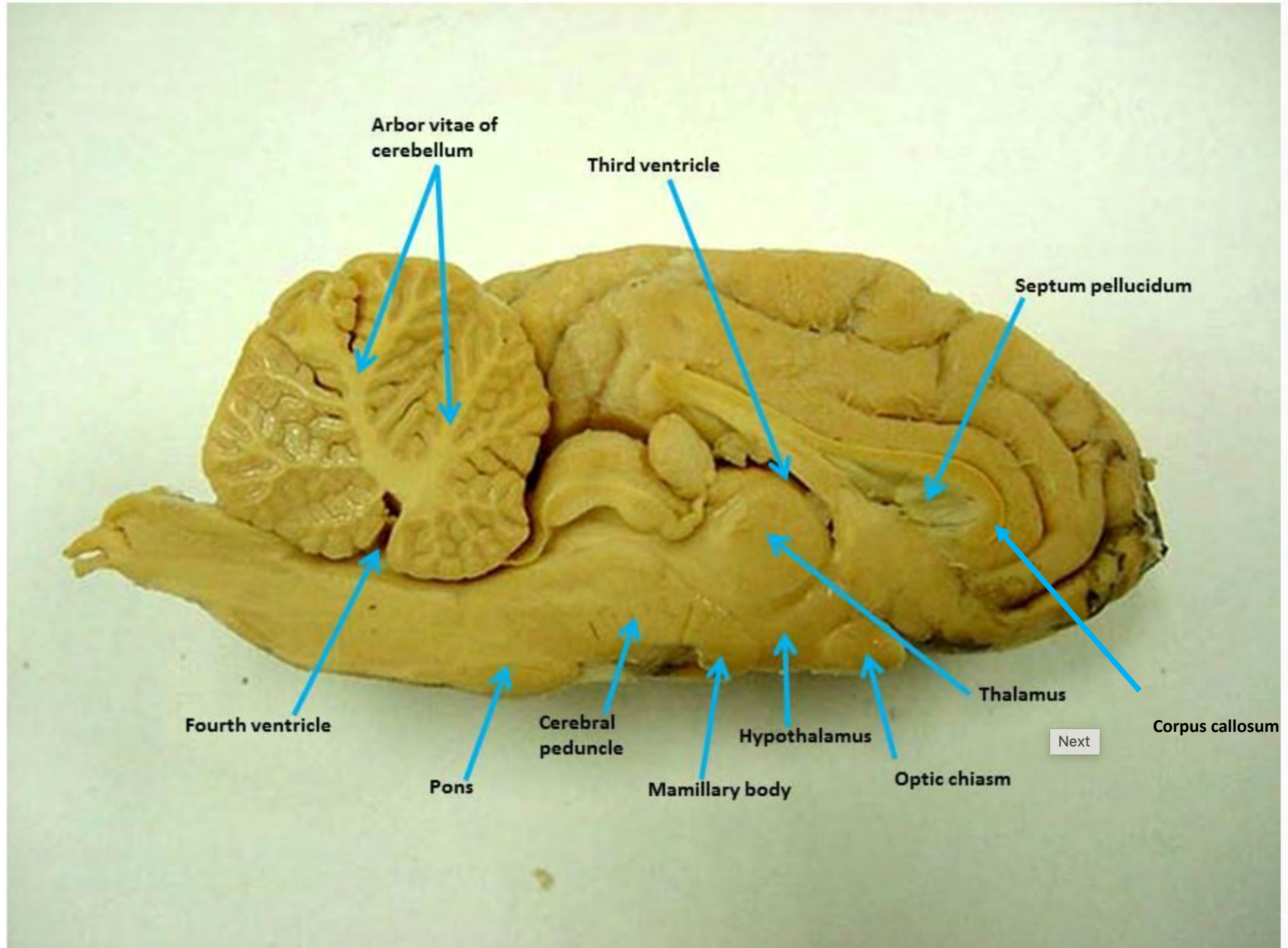

agittal - Septum Labeled





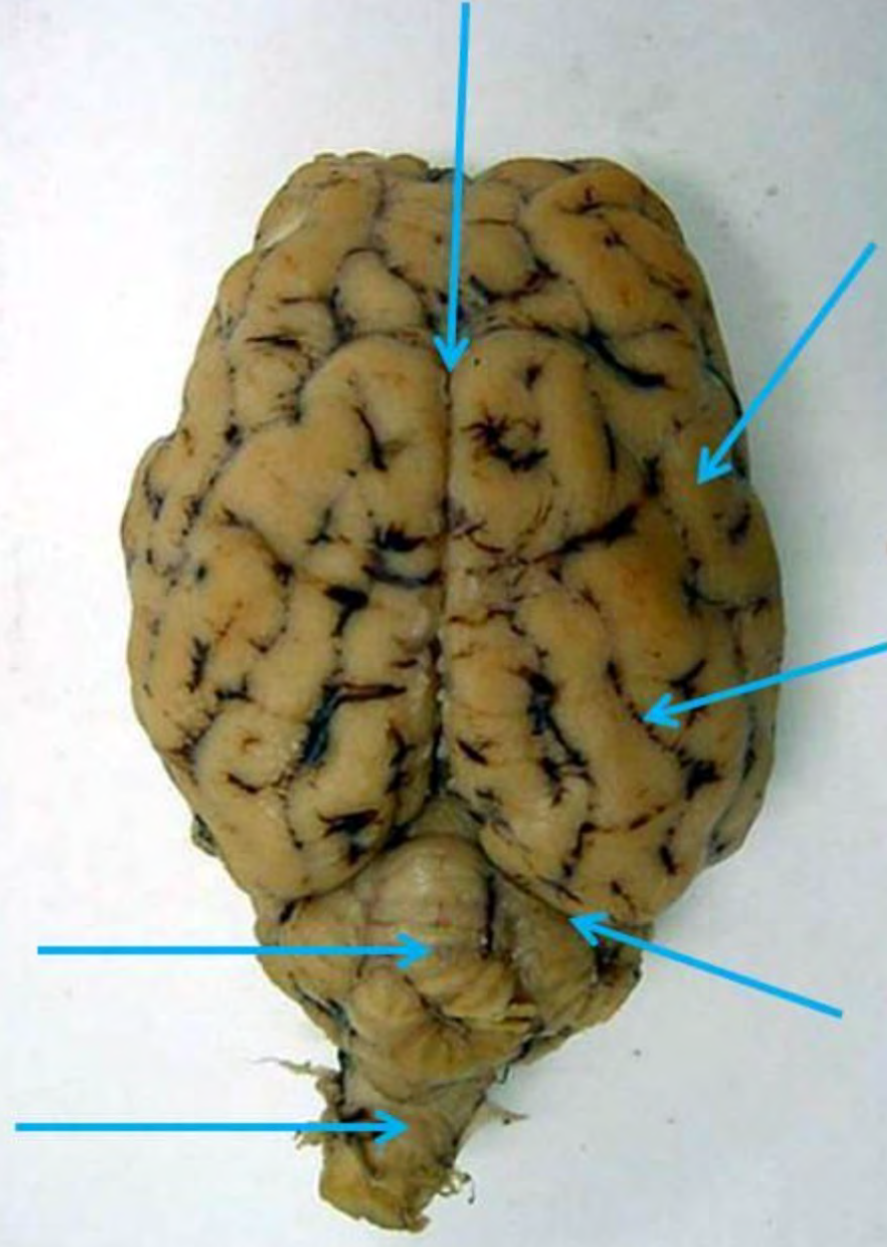

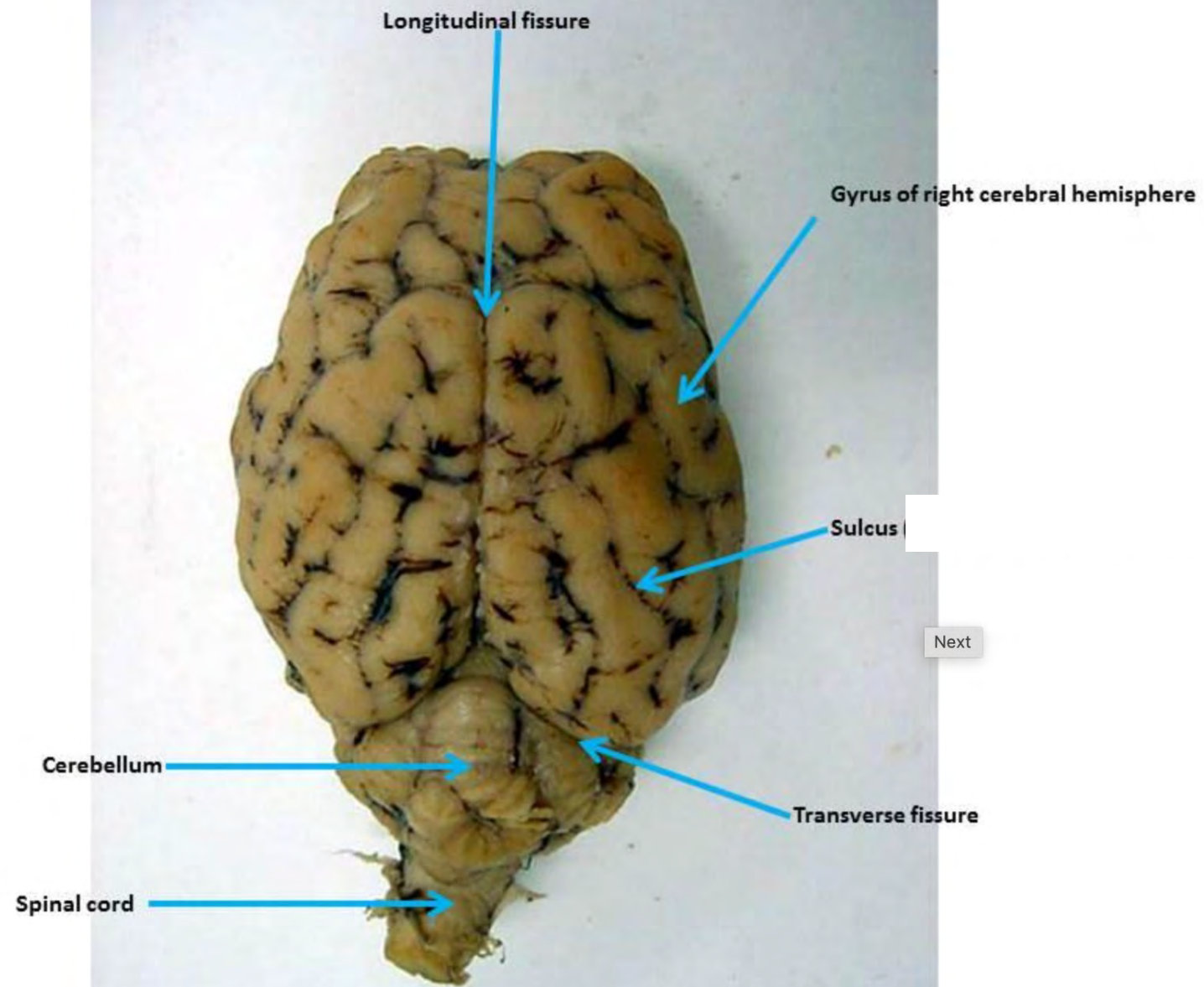

Dorsal Sheep Brain Labeled